



Ultrasound guided local steroid injection versus extracorporeal shockwave therapy in the treatment of plantar fasciitis

Nayera Saber, Hosam Diab, Wael Nassar & Hanaa A. Razaak

To cite this article: Nayera Saber, Hosam Diab, Wael Nassar & Hanaa A. Razaak (2012) Ultrasound guided local steroid injection versus extracorporeal shockwave therapy in the treatment of plantar fasciitis, Alexandria Journal of Medicine, 48:1, 35-42, DOI: [10.1016/j.ajme.2011.11.005](https://doi.org/10.1016/j.ajme.2011.11.005)

To link to this article: <https://doi.org/10.1016/j.ajme.2011.11.005>



© 2011 Alexandria University Faculty of Medicine. Production and hosting by Elsevier B.V. All rights reserved.



Published online: 17 May 2019.



Submit your article to this journal [↗](#)



Article views: 233



View related articles [↗](#)



Citing articles: 3 View citing articles [↗](#)



ORIGINAL ARTICLE

Ultrasound guided local steroid injection versus extracorporeal shockwave therapy in the treatment of plantar fasciitis

Nayera Saber ^{a,*}, Hosam Diab ^b, Wael Nassar ^b, Hanaa A. Razaak ^c

^a Physical Medicine & Rehabilitation Department, Faculty of Medicine, Ain Shams University, Cairo, Egypt

^b Orthopedic Department, Faculty of Medicine, Ain Shams University, Cairo, Egypt

^c Radiodiagnosis Department, Faculty of Medicine, Ain Shams University, Cairo, Egypt

Received 7 September 2011; accepted 22 November 2011

Available online 17 December 2011

KEYWORDS

Shock wave therapy;
Plantar fasciitis;
Ultrasound guided local
injection;
Plantar fascia thickness;
Mayo clinic scoring system

Abstract *Objective:* This study was conducted to compare and evaluate the therapeutic effects of ultrasound guided local steroid injection versus medium frequency shock wave therapy in plantar fasciitis treatment among Egyptian population.

Patients and methods: Between May 2009 and May 2010, 60 patients (27 males, 33 females), otherwise healthy individuals with the diagnosis of unilateral plantar fasciitis were included in this study. All patients underwent subjective assessment following The Mayo clinical scoring system and objective assessment through measuring plantar fascia thickness by US imaging. Patients were randomly classified into two equal groups; group A had ultrasound guided local steroid injection, and group B received high dose of extracorporeal shock wave therapy.

Abbreviations: BMI, body mass index; CS, corticosteroids; ESWT, extracorporeal shockwave therapy; NSAIDs, non-steroidal anti inflammatory drugs; PF, plantar fasciitis; Mayo CSS, Mayo clinical scoring system.

* Corresponding author. Address: Physical Medicine Department, Ain Shams University Hospitals, El Rehab City, Group 7, App. 13, Cairo 61844, Egypt. Tel.: +20 2 26074919; fax: +20 2 26190256.

E-mail address: norazaghloul@yahoo.com (N. Saber).

2090-5068 © 2011 Alexandria University Faculty of Medicine.
Production and hosting by Elsevier B.V. All rights reserved.

Peer review under responsibility of Alexandria University Faculty of Medicine.

doi:10.1016/j.ajme.2011.11.005



Production and hosting by Elsevier

Results: There was a statistically significant reduction in plantar fascia thickness after treatment in both groups, while no statistically significant difference between the study groups. According to assessment with Mayo clinic scoring system, despite the fact that both groups showed statistically significant improvement at the end of follow up period, there was no statistically significant difference between the study groups.

Conclusion: Both treatment groups showed significant clinical and radiological improvement of plantar fasciitis after therapy with statistically non-significant superior results of the extracorporeal shock wave therapy group. However, we do recommend local steroid injection as our preferred method of treatment as it attains clinical improvement at a much better cost effective value.

© 2011 Alexandria University Faculty of Medicine. Production and hosting by Elsevier B.V. All rights reserved.

1. Introduction

Plantar fasciitis (PF) is the most commonly reported cause of chronic pain beneath the heel.^{1,2} About 10% of the population complains of heel pain at some point in life, and the condition accounts for about 2.5 million people each year in the United States.³ The condition is associated with significant morbidity placing activity limitations on the affected patients.⁴⁻⁶

PF is characterized by microscopic tearing of the plantar fascia, which is a long ligament on the bottom of the foot. This ligament (the plantar fascia) is responsible for maintaining the arch of the foot. When the plantar fascia pulls away from the bone, the heel becomes painful. As a result of continuous pulling, tissue may react by filling this space with new bone – a heel spur. Most people think that heel spurs are the cause of their foot pain, but the pain is actually caused by the inflammation or irritation of the plantar fascia and muscle.⁵

PF is characterised by pain at the calcaneal origin of the plantar fascia that is usually worse with their first steps in the morning or after a period of inactivity, and made worse by increased duration of weight-bearing.^{1,2} The most common pathological features are deterioration of collagen fibres, increased secretion of ground substance proteins, focal areas of fibroblast proliferation and vascular congestion.⁶

The diagnosis of plantar fasciitis can be made with reasonable certainty on the basis of clinical assessment alone.⁴

Ultrasonography has been well recognized as an effective imaging diagnostic tool for plantar fasciitis,^{7,8} with advantages of being non-invasive, well tolerated by patients, cost effective, free of radiation, and able to provide perfect spatial resolution for superficial structures.^{9,10} Given the thickening of the plantar fascia as a commonly observed finding with ultrasound in patients with PF, it is postulated that there should be a decrease in the plantar fascia thickness as the patients improve in their symptoms with treatment.¹¹

The goals of treatment are to alleviate pain and restore function. Treatment of plantar fasciitis is mainly conservative, with more than 80–90% of patients responding positively.¹² Surgical treatment with either open or an endoscopic release of the plantar fascia has been recommended in patients who failed to respond to conservative treatment.^{13,14}

Conservative treatment modalities for the treatment of plantar fasciitis includes, among others: non-steroidal anti-inflammatory drugs, heel cushions, stretch exercise, physiotherapy, local injections, and extracorporeal shock wave therapy.^{14,15} The response of plantar fasciitis to any treatment is unpredictable.^{14,16}

Local injection is a commonly used treatment modality for PF. Most authors recommend steroid injection,¹⁶⁻¹⁹ although there are some trials for other injectables like botulinum toxin,²⁰ hyperosmolar dextrose/lidocaine²¹ and autologous platelet concentrate.^{22,23}

Corticosteroids have been shown to inhibit fibroblast proliferation and expression of ground substance proteins. It is possible that these known effects may be of benefit in the treatment of plantar fasciitis, as increased fibroblast proliferation and excessive secretion of proteoglycans are commonly reported features of the condition.^{16,24}

Shock waves (SWs), defined as a sequence of single sonic pulses characterised by high peak pressure, a fast rise in pressure and a short lifecycle, are conveyed by an appropriate generator to a specific target area. Extracorporeal SW therapy was first used on patients in 1980 to break up kidney stones. This technique has been successfully employed in orthopaedic diseases such as pseudoarthrosis, tendinitis, calcification of the shoulder, epicondylitis, plantar fasciitis and several inflammatory tendon diseases. In particular, treatment of the tendon and muscle tissues was found to induce a long-time tissue regeneration effect in addition to having a more immediate analgesic and anti-inflammatory outcome.²⁵⁻²⁷

The FDA approved extracorporeal shockwave therapy (ESWT) for the treatment for plantar fasciitis was in 2000. Since that time, numerous studies have investigated the use of shock wave treatments for recalcitrant cases of plantar fasciitis.²⁴

The ESWT are sound waves that create vibrations and cause controlled injury to the plantar fascia and the surrounding structures at the heel. The body responds by increasing its healing ability at that area, stimulating a repair process. The mechanism of this type of therapy is unknown, however, it has been suggested that ESWT induce micro-destruction of avascular or minimally vascular tissues, which encourage revascularization, the release of local growth factors and the recruitment of appropriate stem cells leading to an enhancement of the intrinsic wound healing process.^{5,19,28,33}

Several previous studies evaluate the effects of either local injection therapy or shock wave therapy versus sham therapy in plantar fasciitis treatment,^{5,26,30,32} but comparison between the therapeutic effects of local steroid injection therapy versus ESWT in PF treatment is lacking in the literature.

The aim of this study was to evaluate and compare the therapeutic effectiveness of ultrasound guided local steroid injection versus ESWT in plantar fascia thickness through both clinical and radiological assessment. And to investigate whether the body mass index (BMI) is a risk factor in each

group. The choice of ultrasound guided technique of steroid injection was related to the accuracy of application and superior results among available literatures.

2. Patients and methods

Between May 2009 and May 2010, 60 patients (27 males, 33 females), otherwise healthy individuals with the diagnosis of unilateral plantar fasciitis were selected from the out-patient clinic of orthopaedic and Physical therapy Departments of Ain Shams University. The diagnosis of PF was made upon the finding of tenderness to pressure at the origin of the plantar fascia on the medial tubercle of the calcaneus, as well as complaint of sharp shooting inferior foot pain, made worse with activity and/or upon arising in the morning.

Inclusion criteria were: (1) symptomatic heel pain of greater than 6 months duration and (2) unsuccessful response to conservative treatment with NSAIDs and stretch exercises. Patients with systemic inflammatory disease, connective tissue disease, herniated intervertebral disc of the lumbar spine, or previous local trauma and those with bilateral plantar fasciitis were excluded from the study. Patients with overt tarsal tunnel syndrome and those who gave history of recent administration of local steroid injection within last 3 months were excluded from the study.

2.1. Study design

All patients underwent functional assessment of pain and its impact on functional status, footwear requirement and effect on the gait by *The Mayo clinical scoring system* (total 100 points) which comprises six parameters; (degree of Pain, activity limitations, footwear or orthotic requirement, plantar heel tenderness, neuropathy, and antalgic gait).³⁵ Scoring is classified as excellent results (90–100 points), good results (80–89), fair (70–79), poor < 70. Weight and height measurements were recorded to calculate body mass index (BMI).

2.2. Radiographic evaluation

All patients were evaluated by plain heel radiographs to diagnose a calcaneal spur or any pre-existing foot anomaly.

2.2.1. Ultrasound protocol

All patients were evaluated through high resolution Ultrasound imaging, to measure the thickness of plantar fascia in the affected and the sound sides. The thickness of the plantar fascia was measured at the thickest portion from the base of the medial calcaneal tubercle where a bright echogenic line was easily visible.

2.2.2. Patient consent

All the selected patients were motivated to the treatment, and they agreed to co-operate and follow the recommendations and instructions of the clinician.

Patients were randomly assigned to two equal treatment groups:

Group A: Treated with palpation guided injection for two sessions with 2 weeks interval.

Group B: Treated with medium energy density (0.28 mJ/mm²); shock wave therapy in the area of maximal tenderness and positive finding by U/S for two sessions with 2 weeks interval.

Local injection for group A was done through aseptic technique, including twice injection of 2 mL of 4 mg/mL (betamethasone dipropionate and betamethasone sodium phosphate), combined with local anaesthetic; 0.5% zylcaine hydrochloride). Injection procedures were separated by 2 weeks.

The patient is placed in the lateral recumbent position with the affected side down. The soft tissue just distal to the calcaneus is palpated, locating the point of maximal tenderness or swelling. At the defined soft tissue area, confirmed by ultrasound, the needle is inserted through the medial heel, perpendicular to the skin and to the long axis of the ultrasound transducer (Figs. 1–3). The needle will be advanced under continuous guidance into the proximal plantar fascia, past the midline of the width of the foot. Injection into the fat pad at the base of the foot was totally avoided.

2.3. Shock wave therapy for group B

The patient was lying in prone position over the treating table, the foot was positioned over pillow to be sure that the foot position remains constant throughout therapy. All the procedures were performed under local transcutaneous ultrasound mediated infiltration of lidocaine hydrochloride gel 2% and was explained to the subject prior to the test. Shockwaves were applied using an electro hydraulic shock wave generator. They were bundled into a focal area guided by LASER locating aid which helps to adjust the focal point for the treatment. The head of the shock wave device was coupled to the most tender point of proximal heel using ultrasonic gel as a coupling medium, and then two series of shocks were applied. The energy intensity applied ranged from 14 to 17 kV, 2 Hz, 1000–1500 pulses and were divided into two distinct directional applica-



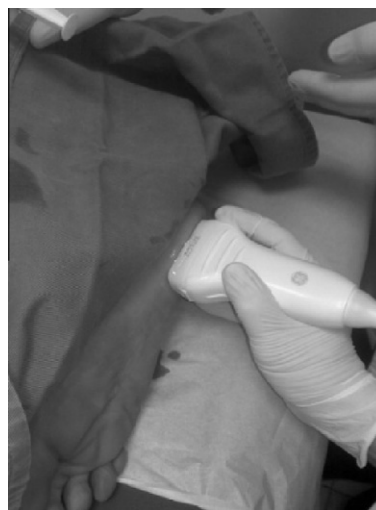

Figure 1 US localization of the trigger point.

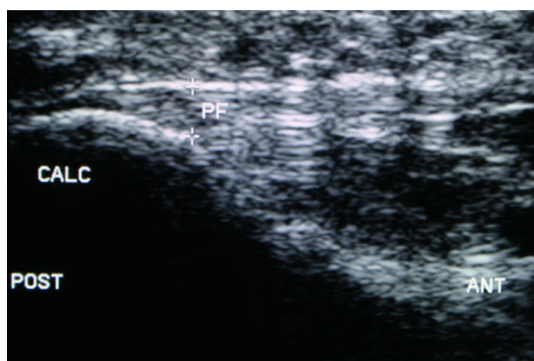

Figure 2 Measurement of plantar fascia thickness.



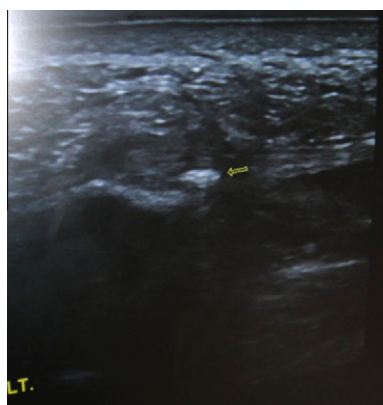

Figure 3 Ultrasound guided injection.



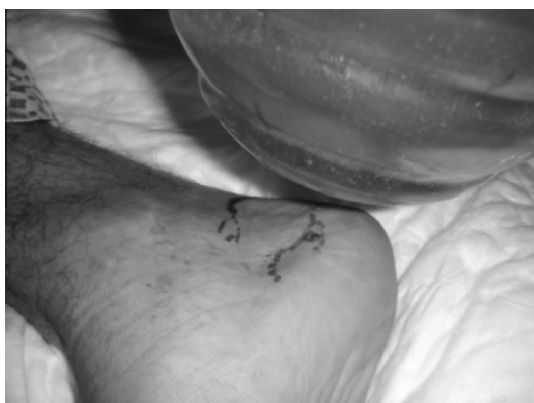

Figure 4 Machine application to the heel.

tions, which were applied at 45° to the target area (Fig. 4). Same technique is repeated after two weeks.

Following treatment, participants will be advised to avoid all running and other high impact activities for at least 2 weeks. Patients were followed-up for a mean of 20 weeks (range 12–24 weeks). At twelve weeks visit, Mayo clinical scoring is recalculated and thickness of plantar fascia is re-examined with ultrasound imaging.

2.4. Statistical analysis

The data was collected and tabulated. Statistics was done using SPSS programme V10. The following tests were done:

- Mean and standard deviation were calculated for numerical variables.
- Paired sample Student's *t*-test was done to compare between two numerical variables (pre and post).
- Independent sample Student's *t*-test was done to compare between two groups regarding numerical variables.
- Pearson correlation coefficient was done to test linear relation between two numerical variables.
- *P* value was calculated for all tests and interpreted as following: <0.05, significant; <0.001, highly significant; >0.05, non-significant.

3. Results

The demographic data of the patients are listed in (Table 1). There was no significant difference in age, sex, or body mass index between the two treatment groups.

Twenty patients had calcaneal spurs in their heel on X-ray films. All of the spurs discovered incidentally on X-ray.

At 12 weeks follow up, subjective assessment with Mayo clinic scoring system and objective assessment through measuring the thickness of planter fascia. The recorded data are analysed and statistical analysis was conducted with preoperative values.

Objective analysis through measurement of the thickness of plantar fascia in the ultrasound guided injection group (group A) showed statistically significant improvement from a mean of 5.9567 ± 0.4591 before treatment to a mean of $3.5433 \pm .3148$ after treatment ($t = 39.33$, $P < 0.00$) (Table 2).

Table 2 showed significant decrease in PF thickness post treatment as well as significant increase in Mayo CSS post treatment in group A.

The group of ESWT (group B) had also showed significant decrease in plantar fascia thickness from $5.9367 \pm .5353$ be-

Table 1 Demographic data of the two treatment groups.

	Group A (U/S guidedlocal injection)	Group B (ESWT)	<i>t</i>	<i>P</i> value
Age (years)	34.2333 ± 6.6731	34.2667 ± 7.1916	-.019	0.985
Sex (M/F)	14/16	13/17		
BMI	28.8000 ± 2.6182	29.2333 ± 2.8969	-.608	0.546

Table 2 Comparison between PF thickness pre and post treatment in group A. Comparison between Mayo CSS pre and post treatment in group A.

Before treatment	Post treatment	<i>t</i>	<i>P</i>
<i>PF thickness</i>			
5.9567 ± 0.4591	3.5433 ± 0.3148	39.33,	<0.001
<i>Mayo CSS</i>			
46.66 ± 10.44	84.00 ± 6.6176	23.549	<0.001

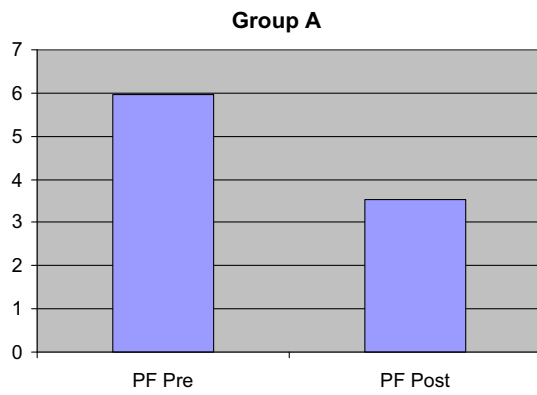

Figure 5A Comparison between PF thickness pre and post treatment in Group A.

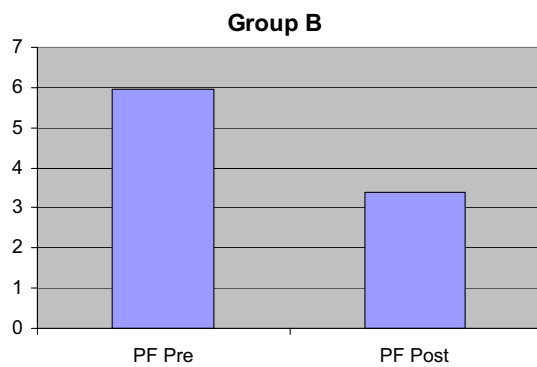

Figure 5B Comparison between P thickness pre and post treatment in Group B.

fore treatment to a mean of $3.3733 \pm .4152$ after treatment ($t = 35.7, P < 0.001$) (Figs. 5(A and B) and 6(A and B)).

Subjective analysis according to Mayo clinic scoring system, patients within ultrasound guided injection group (group A) showed statistically highly significant improvement from a mean of 46.66 ± 10.44 pre injection to a mean of 84.00 ± 6.6176 post injection ($t = -23.549, P < 0.001$) with 8 (13%) patients had excellent score. Table 2. The ESWT group (group B) had also showed highly significant improvement from 46.8333 ± 9.60 pre ESWT to a mean of 85.83 ± 6.83 post ESWT ($t = -24.984, P < .001$), with 17 (28%) patients had excellent score.

On comparing the change in Plantar fascia thickness between group A & B pre treatment and post treatment it showed non-statistically significant difference between 2 groups ($t = 0.155, P = 0.877$ and $t = 1.78, P = 0.079$, respectively).

Moreover, there was no statistically significant difference in Mayo CSS score between the two treatment groups before and after treatment ($t = -0.064, P = 0.949$ and $t = -1.056, P = 0.296$, respectively) (Table 2).

Groups A and B were further analysed by way of the Pearson correlation analysis to reveal a significant positive correlation between the plantar fascia thickness **before treatment** and **BMI** ($rA = .420, PA < .05$ and $rB = 0.392, PB < 0.05$, respectively) (Fig. 7A and B), and a significant negative correlation between plantar fascia thickness **before treatment** and

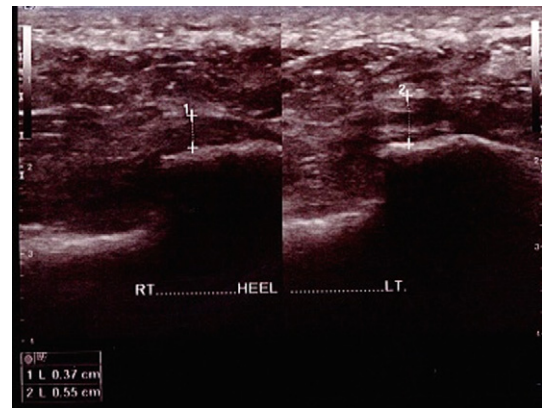

Figure 6A PF thickness pre treatment for pt No. 9.

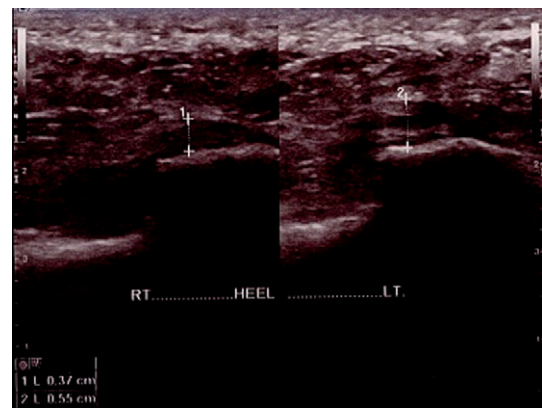

Figure 6B PF thickness post treatment for pt No. 9.

the **Mayo CSS pre treatment** ($rA = 0.681, rB = 0.671$, respectively, and $PA = 0.001, PB = 0.001$, respectively).

At a mean follow-up of 4.3 months (range 3–6 months), 90% of patients in both treatment groups showed good to excellent results according to Mayo clinic scoring system. Two patients in each group (7%) showed poor response to treatment.

A total of six patients (20%) showed recurrent symptoms of plantar fasciitis. The time before recurrence ranged from 5 months to 7 months (mean 6.1 months). The recurrent patients included three patients from each treatment group. There were no haematoma, bruising or swelling over the treated area in both groups.

4. Discussion

Although the most common cause of heel pain is plantar fasciitis, the aetiology and treatment are still not fully understood.^{14,36,37} The diagnosis of plantar fasciitis is based on the patient's history and physical findings for at least 6 months.⁴ This is in accordance with most studies which included only patients who had symptoms for 6 months or longer, and who had failed conservative treatment.³⁵ The population shared in this study comprised of 35 females (58%) and 25 males (42%) with average age 34.23 ± 6.67 and BMI

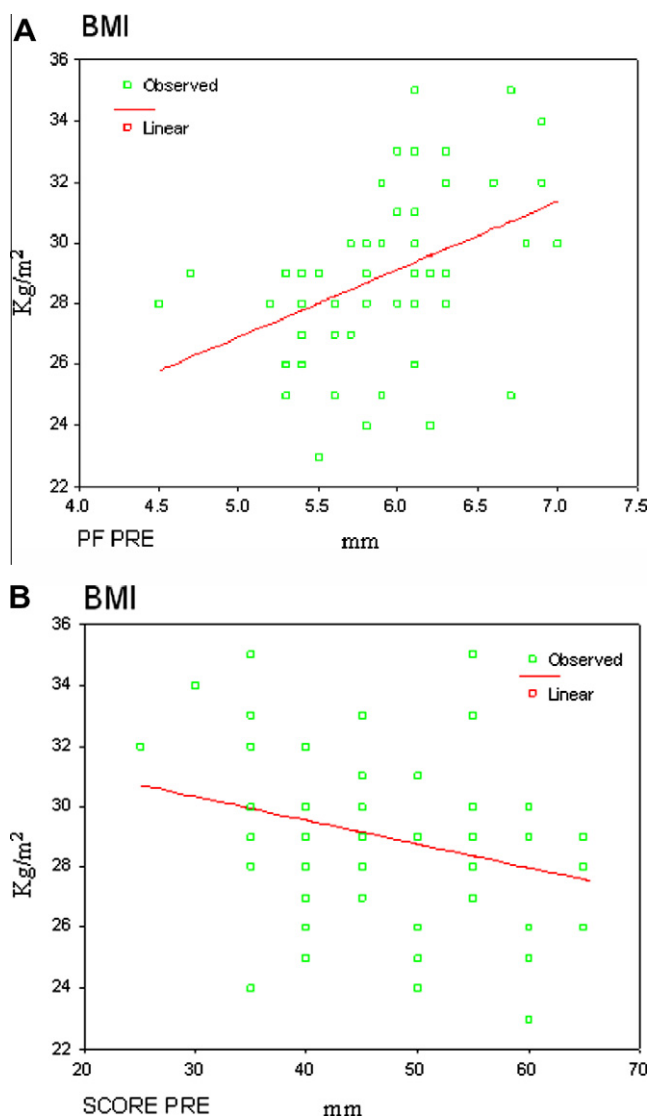

Figure 7 Correlation between the plantar fascia thickness before treatment and BMI in group A and group B.

28.8000 ± 2.61 randomly divided into two equal groups with no statistically significant difference between them.

The accuracy of radiological studies in diagnosing plantar heel pain is unknown. In the current study, measurement of PF thickness by high resolution US technique was chosen based on confirmed published data that (US) has been well recognized as an effective imaging diagnostic tool for PF, and able to provide perfect spatial resolution for superficial structures and correlated with Patient Self Reported Improvement.^{8,13,39} Moreover, Ultrasound is superior to MRI for diagnosis of plantar fibroma as small low signal lesions on MRI are similar to the normal plantar fascia signal. Ultrasound demonstrates low echogenicity compared with the echogenic plantar fascia.⁸

Thickening of the plantar fascia insertion more than 4 mm would be abnormal and more than 5 mm is suggestive of plantar fasciopathy. This was confirmed by Hammer et al. and Karabay et al.^{13,39} In the current study, mean PF thickness of group A pre-treatment is 5.9567 ± 0.4591 and $5.9367 \pm$

5.5353 for group B. As the efficacy of intralesional steroid injection has been proven in multiple literatures.^{41,42} In current study, group A, the US guided local steroid injection technique was performed and preferred on palpation guided local injection, to ensure accuracy of application and the objective evaluation of prognosis. This was previously confirmed in the literature, by many authors⁴³ who did document in their study that ultrasound guided injection is superior to palpation guided technique in both the reduction of thickness and recurrence rate of plantar fasciitis. However, others considered there were no statistically significant differences in the plantar fascia thickness and visual analogue scale of pain among groups treated by those two techniques. Accordingly, some authors recommended both techniques as more efficacious and cost effective than other modalities including ESWT.⁴⁴ Selection of a particular CS agent for local injection varies across disciplines, with limited evidence available to assist in decision-making.^{45,46} In relation to treatment outcomes, systematic reviews of randomised trial data have revealed no difference in clinical efficacy between various CS types. Additionally, high solubility preparations (e.g. Betamethasone sodium phosphate) are thought to reduce the risk of post-injection flare and soft-tissue atrophy.³¹

Accordingly, Betamethasone sodium phosphate was considered the most appropriate corticosteroid for use in this trial. This is comparable to Andrew et al. and Tsai et al.,^{34,47} they use Betamethasone and lidocaine in their design, they reported that the thickness had decreased significantly 3 months after injection.

In current study, 3 months later, Reassessment by Ultrasound imaging and subjective assessment by Mayo CSS was performed for both groups. Group A, showed significant improvement in the subjective (Mayo CSS) and in the objective (Plantar fascia thickness) assessment methods. This is in accordance to Tsai et al. and Yucel et al.,^{34,48} they mentioned significant improvements in plantar fascia thickness, fat pad thickness, and VAS without significant deterioration of the mechanical properties of the heel pads, in all patients receiving US guided local steroid injection.

Extracorporeal shockwave therapy (ESWT) for the treatment of musculoskeletal (MSK) disorders evolved in Europe in the early 1990s.^{24,29,30} The efficacy of ESWT may be based on an enhancement of the wound healing cascade; a conversion of a chronic wound to an acute wound, which can then go a normal physiological wound healing process.⁴² Furthermore, clinical observations indicate an immediate increase in blood flow around the treated area. Nevertheless, the biochemical mechanisms comprise neovascularization at the tendon junction by inducing of early release of angiogenesis-mediated growth and proliferating factor.^{33,35,42}

Based on these data, ESWT is applied in two sessions under local transcutaneous ultrasound mediated infiltration of local anaesthetic to group B as a comparative non-invasive treatment to local steroid injection. Therapy is of an energy density 0.28 mJ/mm^2 , 2 Hz, 1000–1500 pulses for two sessions. This is quiet similar to ESWT parameters used by Wen et al.,³⁵ their patients received 1000 impulses at 16 kV, medium-energy (0.55 mJ/mm^2) in a single session. In current study, plantar fascia thickness reduction was statistically significant from (5.93 ± 0.53) pre ESWT to a mean of (3.37 ± 0.41), 12 weeks post ESWT. This is in agreement with Khan et al., Speed and Theodre et al., all of them reported significant reduction in plantar fascia thickness.^{14,28,38}

The results of this study were in agreement with the hypothesis of a significant decrease in plantar fascia thickness associated with symptomatic improvement in the patient group with PF subjective assessment by Mayo CSS was performed 3 months later and group B showed significant improvement in Mayo CSS score ($t = -24.984$, $P < 0.001$) with 52 (86.6%) patients showed good to excellent results. These findings were in common with Wang et al.,³³ they compared the effect of ESWT vs. conservative treatment for plantar fasciitis, the patients experienced significant improvement in pain and function by Mayo CSS. Additionally, Wen et al. reported that Mayo CSS score increased post ESWT with good to excellent result rate $86.9 + 18.2$.³⁸ A recent Study in 2006 compared ESWT versus a sham procedure in 172 patients. The researchers found a statistically significant improvement of function and reduction of pain of group treated by ESWT over the sham treatment after 12 weeks and the patients experienced no significant complications or side effects.²⁰ A meta-analysis identified eight acceptable studies of sufficient duration of follow up (one year after treatment); the report concluded that the therapeutic application of ESWT is clinically effective for the treatment of chronic proximal plantar fasciitis.^{26,49}

It was found that BMI of both groups (28.8 ± 2.61 and 29.523 ± 2.896) respectively, falls in the overweight category and there was a significant positive correlation between BMI and PF thickness pre treatment in both groups. This is in accordance with Ozdemir et al. and Heurta et al. they reported a significant positive correlation between BMI and Plantar fasciitis.^{9,40} This could be referred to possible association between plantar fasciitis formation and overloading, as overweight lead to chronic stretch and focal pressure on plantar fascia lead to PF.¹¹

In the current study, the reduction of plantar fascia thickness measured by U/S in both groups was statistically significant post treatment after 12 weeks. Although, the reduction in the thickness was more in ESWT group than local injection group, yet did not reach significant value. Those results are similar to those reported by Porter and Shaadbolt, found that ESWT and CS injection proved significant improvements in visual analogue scale and heel tenderness index scores, but between the two groups there was no significant difference in the VAS score change 3 months after treatment.¹⁸

Recently, Yucel et al.⁴⁴ compared high-Dose ESWT and intralesional CS injection in the treatment of PF. In their study, they reported that the two treated groups showed significant improvements in visual analogue scale and heel tenderness index scores, but between the two groups there was no significant difference 3 months after treatment. Pribut, found out that CS injection and ESWT are successful treatment modalities for plantar fasciitis. However, local corticosteroid injection treatment is cost effective compared with ESWT, and CS injection may be the first treatment choice according to their results.¹⁷

Others studies for PF have had conflicting results; undoubtedly that many issues surrounding ESWT like shockwave dosage, high versus low-energy ESWT, and the number of sessions required for a therapeutic effect.³⁴ while, It was previously ascertained that efficacy of ESWT may be highly dependent upon machine types and treatment protocols.^{28,36} However, much more work needs to be done in order to determine the best protocols and patient selection for the use of shock wave therapy.²⁷

5. Conclusion

Both local steroid injection and ESWT are proved effective in treatment of plantar fasciitis. Both groups showed significant clinical and ultrasound documented improvement of their disease after therapy with a slightly superior results of the ESWT group, yet we do recommend local steroid injection as our preferred method of treatment being more cost effective and has more reproducible results regardless of the machine or the operator. However, ESWT should be considered prior to any surgical treatment for recalcitrant PF.

Acknowledgement

We are appreciating the effort and cooperation by Dr. Mohammed ElTohamy for adding to this worthy work by accomplishing the statistics package of results.

References

1. Aldridge T. Diagnosing heel pain in adults. *Am Fam Physician* 2004;**70**:332–8.
2. Almekinders L, Temple J. Etiology, diagnosis and treatment of tendonitis: an analysis of the literature. *Med Sci Sports Exerc* 1998;**30**:1183–90.
3. APMA News Release: <http://www.apma.org/> [April 11, 2001].
4. Cole C, Craig Seto C, John J. Plantar fasciitis: evidence-based review of diagnosis and therapy. *Am Fam Physician* 2005;**72**(11):2237–42.
5. Rompe J, Cacchio A, Weil L, Furia J, Haist J, Reiners V, et al. Low energy extracorporeal shockwave therapy for painful heel. *Arch Orthop Trauma surg* 1996;**115**:75–9.
6. Buchbinder R. Plantar fasciitis. *N Eng J Med* 2004;**350**:2159–66.
7. Karabay N, Toros T, Hurel C. Ultrasonographic evaluation in plantar fasciitis. *J Foot Ankle Surg* 2007;**46**(6):442–6.
8. McNally EG, Shetty S. Plantar fascia: imaging diagnosis and guided treatment. *Semin Musculoskelet Radiol* 2010;**14**(3):334–343.
9. Ozdemir H, Yilmaz E, Murat A, Karakurt L, Poyraz A, Ogur E. Sonographic evaluation of plantar fasciitis and relation to body mass index. *Eur Radiol* 2005;**54**:443–7.
10. Sabir N, Demirlenk S, Yagei B, Karabulut N, Cubukeu S. Clinical utility of sonography in diagnosing plantar fasciitis. *J Ultrasound Med* 2005;**24**:1041–8.
11. Fabrikant J, Tae Soon Parkb TS. *Plantar fasciitis; treatment outcome study: plantar fascia thickness measured by ultrasound and correlated with patient self reported improvement* 2009;1–19.
12. Tsai W, Hsu C, Chen C, Chen M, Yu T, Ying-Jen Y. Plantar fasciitis treated with local steroid injection: comparison between sonographic and palpation guidance. *Journal of Clinical Ultrasound* 2006;**34**(1):12–6.
13. Hammer DS, Adam F, Kreutz A, Rupp S, Kohn D, Seil R. Ultrasonographic evaluation at 6-month follow-up of plantar fasciitis after extracorporeal shock wave therapy. *Arch Orthop Trauma Surg* 2005;**125**(1):6–9.
14. Kulkarni R. Conservative treatment of plantar fasciitis. *Indian J Orthop* 2004;**38**:121–3.
15. Malay S. Extracorporeal Shockwave Therapy versus placebo for the treatment of chronic proximal plantar fasciitis: randomised controlled, double blinded, Multicenter intervention Trial. *JFAS* 2006;**45**(4):196–209.
16. Keating C, Burke S, Walsh A, Kearns S. Injection of local anaesthetic and steroids for the treatment of plantar fasciitis under general anaesthetic. *J Bone Joint Surg* 2010;**92-B**(1):48.

17. Pribut S. Current approaches to the management of plantar heel pain syndrome, including the role of injectable corticosteroids. *J Am Podiatr Med Assoc* 2007;**97**(1):67–8.
18. Porter M, Shaadbolt B. Intralesional corticosteroid injection versus extra- corporeal shockwave therapy for plantar fasciopathy. *Clin J Sport Med* 2005;**15**:119.
19. Tsai W, Wang C, Tang F, Hsu T, Hsu K, Wong M. Treatment of proximal plantar fasciitis with ultrasound-guided steroid injection. *Arch Phys Med Rehabil* 2000;**81**(10):1416–21.
20. Huang Y, Wei SH, Wang H, Lieu F. Ultrasonographic guided botulinum toxin type A treatment for plantar fasciitis: an outcome-based investigation for treating pain and gait changes. *J Rehabil Med* 2010;**42**(2):136–40.
21. Ryan MB, Wong AD, Gillies JH, Wong J, Taunton JE. Sonographically guided intratendinous injections of hyperosmolar dextrose/lidocaine: a pilot study for the treatment of chronic plantar fasciitis. *Br J Sports Med* 2009;**43**:303–6.
22. Barrett S, Erredge S. Growth factors for chronic plantar fasciitis? 2004; 17(11). <http://podiatryinsitute.com/info> [Medline].
23. Corotti S, Vaquero R, Beltran B, Miranda de Larra. Treatment of chronic plantar fasciitis with autologous platelet concentrate. *J Bone Joint Surg* 2009;**91-B**(I):162.
24. Alvarez R. Preliminary results on the safety and efficacy of the Ossatron for treatment of plantar fasciitis. *Foot Ankle Int* 2002;**23**(3):197–203.
25. Khan F, Harty J, Healy C, Stack R, Hession P, D'Souza L. Extracorporeal shockwave therapy for the treatment of plantar fasciitis. *J Bone Joint Surg* 2010;**88-B**(II):286.
26. Moretti B, Garafalo R, Patella V, Sisti G, Cornado M. Extracorporeal shock wave therapy in runners with a symptomatic heel spur. *Knee Surg Sports Traumatol Arthrosc* 2006;**14**(10):1029–32.
27. Sofia M, Alessandra D, Elisabetta C, Ernesto A, Ernst M, Hisanori H. Extracorporeal shock wave therapy in inflammatory diseases: molecular mechanism that triggers anti-inflammatory action. *Curr Med Chem* 2009;**16**(19):2366–72.
28. Theil M. Application of shock waves in medicine. *Clin Orthop* 2001;**387**:18–21.
29. Wang C. An overview of shockwave therapy in musculoskeletal disorders. *Rev Chan Gung Med J* 2003;**26**:220–32.
30. Ogden JA, Alvarez RG. Extracorporeal shockwave therapy for chronic proximal plantar fasciitis. *Clin Orthop Relat Res* 2001;**387**:47–59.
31. Skedros JG, Hunt KJ, Pitts TC. Variations in corticosteroid/anesthetic injections for painful shoulder conditions: comparisons among orthopaedic surgeons, rheumatologists, and physical medicine and primary-care physicians. *BMC Musculoskelet Disord* 2007;**6**:63.
32. Wang C, Chen H, Huang T. Shockwave Therapy for Patients with Planter Fasciitis: A One-Year Follow-up Study. *Foot Ankle Int* 2002;**23**(3):204–7.
33. Wang C, Yang k, et al. Shockwave therapy enhanced neovascularization at tendon-bone junction. A study in rabbits. *J Orthop Res* 2003;**21**:984–9.
34. Ogden JA, Alvarez RG, Marlow M. Shock wave therapy for chronic proximal plantar fasciitis: a meta analysis. *Foot Ankle Int* 2002;**23**(4):301–8.
35. Wen-hong L, Chin-Jung H, Horng-Chaung H, Kuo-Fung T. Clinical application of extracorporeal shock wave therapy in treatment of plantar fasciitis. *Mid Taiwan J Med* 2006(11);230–5.
36. Crawford F, Thomson C. Interventions for treating plantar heel pain. *Cochrane Database Syst Rev* 2003(3);CD000416.
37. Pearl J. *JAMA* 2002;**288**(11):1337–64.
38. Theodore G, Buch M, Amendola A, Bachmann C, Fleming L, Zingas C. Extracorporeal shock wave therapy for the treatment of plantar fasciitis. *Foot Ankle Int* 2004;**25**(5):290–7.
39. Karabay N, Toros T, Hurel C. Ultrasonographic evaluation in plantar fasciitis. *J Foot Ankle Surg* 2007;**46**(6):442–6.
40. Huerta J, Garcia J, Matamoros E, Matamoros J, Martinez T. Relationship of body mass index, ankle dorsiflexion, and foot pronation on plantar fascia thickness in healthy, asymptomatic subjects. *J Am Podiatr Med Assoc* 2008;**98**:379–85.
41. Riddle D, Pulisic M, Pidcoe P, Johnson R. Risk factors for plantar fasciitis: a matched case-control study. *J Bone Joint Surg Am* 2003;**85-A**:872–7.
42. Speed C. Extracorporeal shockwave therapy in the management of chronic soft tissue conditions. *J Bone Joint Surg Br* 2004;**86**(2):165–71.
43. Wang C. An overview of shockwave therapy in musculoskeletal disorders. *Rev Chan Gung Med J* 2003;**26**:220–32.
44. Yucel I, Oztura KE, Demirara Y, Degirmenci E, Kaynak G. Comparison of high-dose extracorporeal shockwave therapy and intralesional corticosteroid injection in the treatment of plantar fasciitis. *J Am Podiatr Med Assoc* 2010;**100**(2):105–10.
45. Kalaci A, Çakici H, Hapa O, Nedim A, Dogramaci Y, Teoman Toni T. Treatment of plantar fasciitis using four different local injection modalities: a randomized prospective clinical trial. *J Am Podiatr Med Assoc* 2009;**99**(2):108–13.
46. Sorrentino F, Iovane A, Vetro A, Vaccari A, Mantia R, Midiri M. Role of high resolution ultrasound in guiding treatment of idiopathic plantar fasciitis with minimally invasive techniques. *Radiol Med* 2008;**113**:486–95.
47. Andrew A, Karl B, Mark F, Adam R, Adam D, Hylton B. Ultrasound guided injection of dexamethasone versus placebo for treatment of plantar fasciitis: protocol for a randomised controlled trial. *J Foot Ankle Res* 2010;**3**:15.
48. Yucel I, Yazici B, Degirmenci E, Erdogmus B, Dogan S. Comparison of ultrasound-, palpation-, and scintigraphy-guided steroid injections in the treatment of plantar fasciitis. *Arch Orthop Trauma Surg* 2009;**129**(5):695–701.
49. Speed C, Nichols D, Wies J, Humphreys H, Richards C, Burnet S. Extracorporeal shock wave therapy for plantar fasciitis. A double blind randomised controlled trial. *J Orthop Res* 2003;**21**(5): 937–40.